Read Free Basic And Clinical Anatomy Of The Spine Spinal Cord And Ans 2e



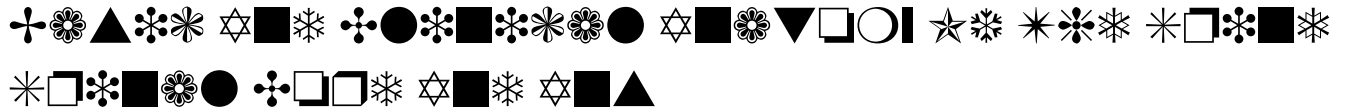

Read Free Basic And Clinical Anatomy Of The Spine Spinal Cord And Ans 2e



Read Free Basic And Clinical Anatomy Of The Spine Spinal Cord And Ans 2e



Read Free Basic And Clinical Anatomy Of The Spine Spinal Cord And Ans 2e



Read Free Basic And Clinical Anatomy Of The Spine Spinal Cord And Ans 2e



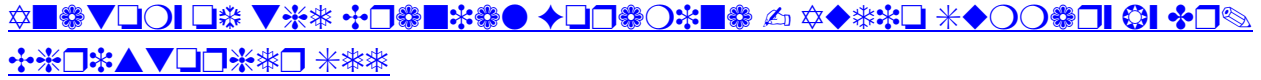

Read Free Basic And Clinical Anatomy Of The Spine Spinal Cord And Ans 2e



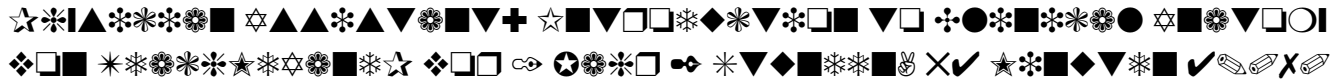

Read Free Basic And Clinical Anatomy Of The Spine Spinal Cord And Ans 2e

